



PATIENT PRESENTING CLINICAL SIGNS

Norman King History: Cruciate tear – pre-GA ultrasound as mildly elevated ALT activity on bloods.

SPECIES Physical Examination: Cruciate injury, mild ectropion with chronic conjunctivitis.

Canine Urinalysis: N/A.

CBC: Normal.

BREED Serum Biochemistry: Mildly elevated ALT activity.

Mastiff Radiographic Findings: N/A.

SEX

MN

AGE

4 years

WEIGHT

90 kg

INTERPRETED BY

Remo Lobetti, BVSc,
MMedVet (Med), PhD,
Dipl. ECVIM

ULTRASONOGRAPHIC EXAMINATION OF THE ABDOMEN

Urinary System

Full urinary bladder with a normal thickness and appearance of the wall. Normal anechoic urine with no sediment or uroliths evident.

Normal trigone area, proximal urethra, and iliac blood vessels.

Normal iliac lymph nodes. Visible left ureter, right ureter not visualized.

Normal renal size (left 8.9 cm, right 9 cm), echogenic appearance, cortico-medullary differentiation, pelvis, and capsule.

Reproductive System

Small hypoechogenic (1.5 cm) prostate.

Adrenal Glands

Poorly visualized but appear to be of normal shape, size, echogenic appearance, and position.

Spleen

Normal size (2.2 cm) and echogenic appearance. Smooth homogenous parenchyma, smooth curvi-linear capsule, and normal vasculature. No evidence of inflammatory, neoplastic, infarction, or infiltrative changes noted.

Liver

Normal size, echogenic appearance, and portal markings. No nodules or masses evident. Small gall bladder containing normal anechoic bile. Normal thickness and echogenic appearance of the gall bladder wall. Normal bile duct.

Gastrointestinal

Normal appearance of the stomach, duodenum, small intestine, ileo-cecal junction, and colon with normal thickness (duodenum 0.45 cm, jejunum 0.5 cm colon 0.13 cm), layering and peristaltic activity.

IMAGING PERFORMED BY

Dr Alastair Westcott,
DVM

HOSPITAL NAME

REFERRING VET

Dr Alastair Westcott,
DVM

INVOICE

302573

DATE

9/27/21



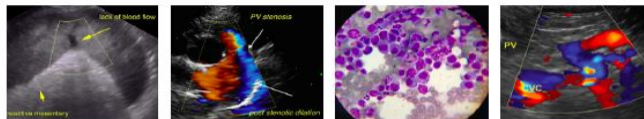

PATIENT *Pancreas*

Norman King Normal size (left 1.2 cm, right 0.7 cm) and echogenic appearance. Normal echogenic appearance of the mesentery and fat surrounding the pancreas.

SPECIES *Free Abdomen*

Canine No mesenteric lymphadenomegaly.
No ascites.

BREED

Mastiff

SEX

MN

AGE

4 years

WEIGHT

90 kg

ULTRASONOGRAPHIC FINDINGS

Primary Findings:

- None.

Secondary Findings:

- None.

INTERPRETATION OF THE FINDINGS & FURTHER RECOMMENDATIONS

Normal ultrasound examination of the abdomen.

INTERPRETED BY

Remo Lobetti, BVSc,
MMedVet (Med), PhD,
Dipl. ECVIM

The information and recommendations provided are based on the images presented by the referring veterinarian. No evaluation can be communicated regarding pathology that was not visible in the image/video clips provided.

IMAGING PERFORMED BY

Dr Alastair Westcott,
DVM

Thank you for this referral. If the clinical or image interpretation does not parallel your findings or if I can be of any further assistance, please contact me.

HOSPITAL NAME

Remo Lobetti, BVSc, MMedVet (Med), PhD, Dipl. ECVIM (Internal Medicine)
rlobetti@mweb.co.za

REFERRING VET

Dr Alastair Westcott,
DVM

INVOICE

302573

DATE

9/27/21